

Mesothelial cells

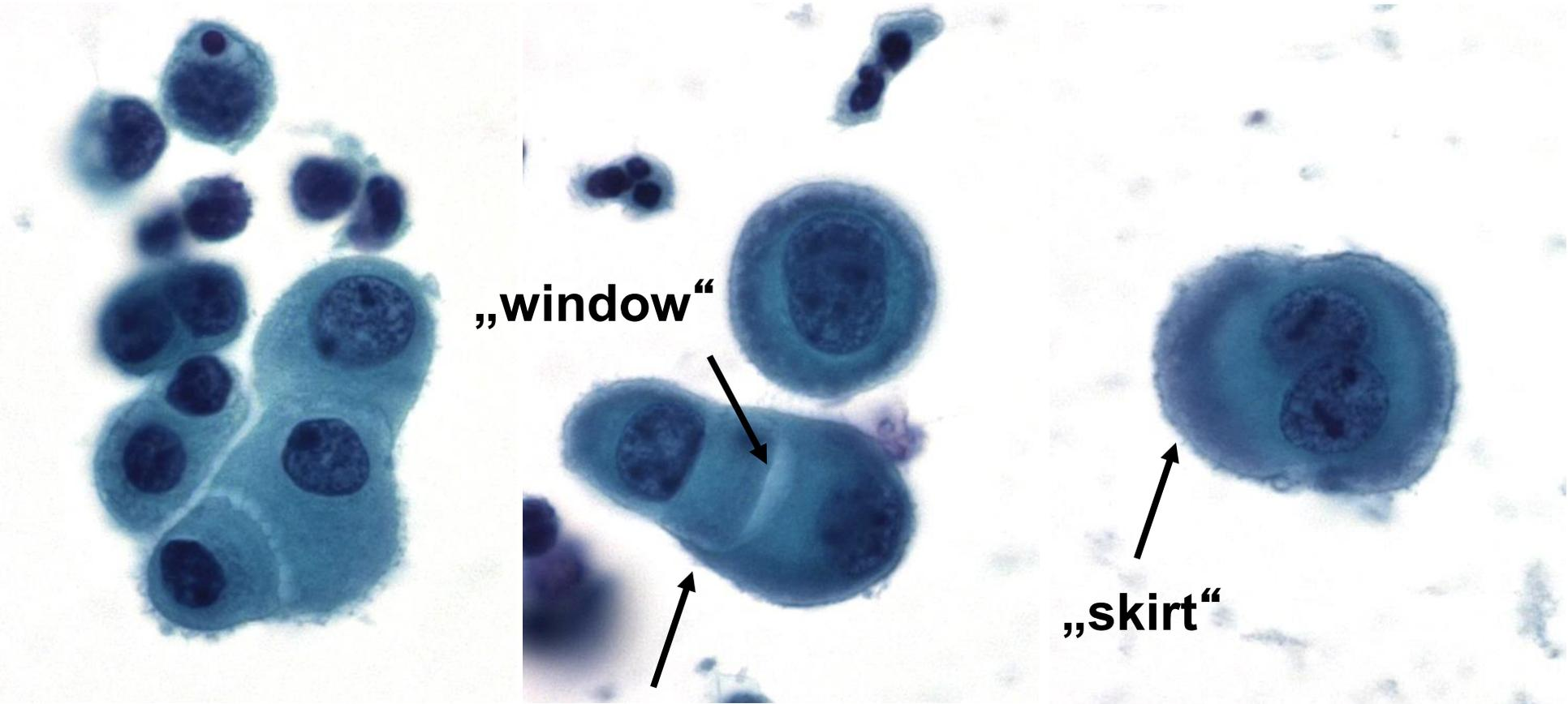

„window“

„skirt“

„hugging“

Mesothelial proliferation

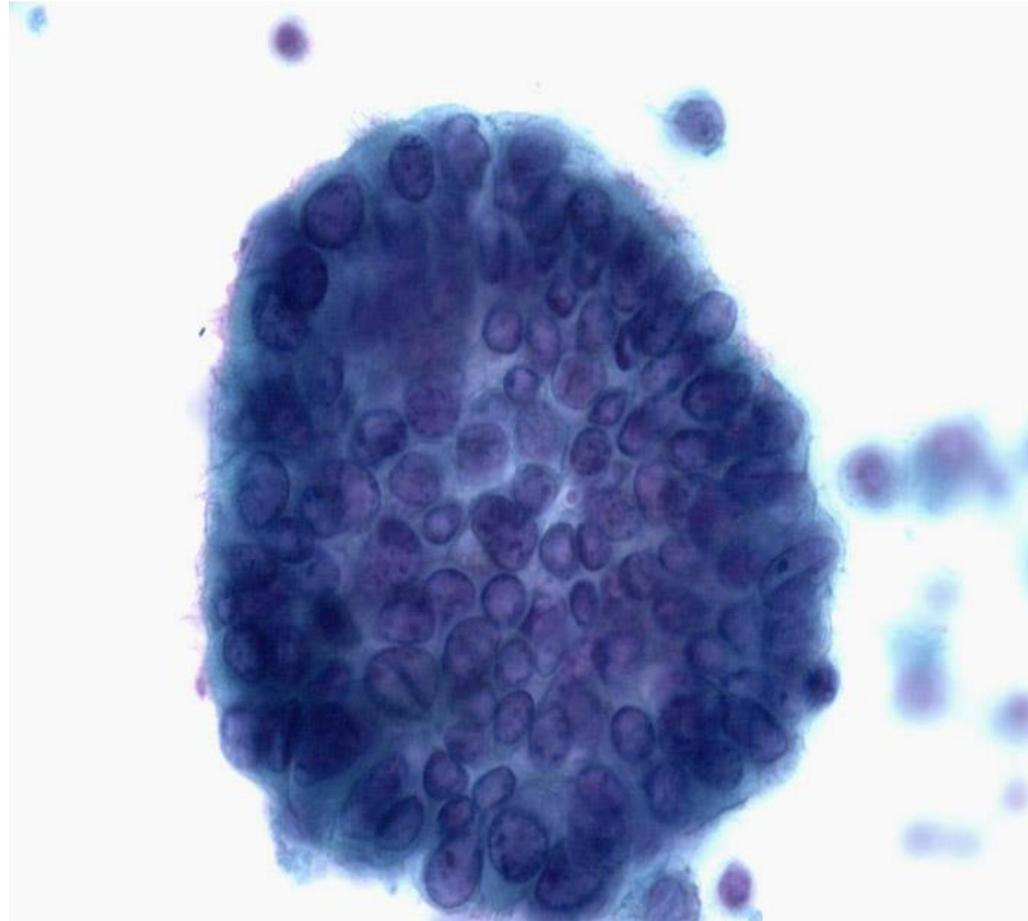

pericard - douglas/peritoneal lavage - drainage

Cellule mesoteliali iperplastiche

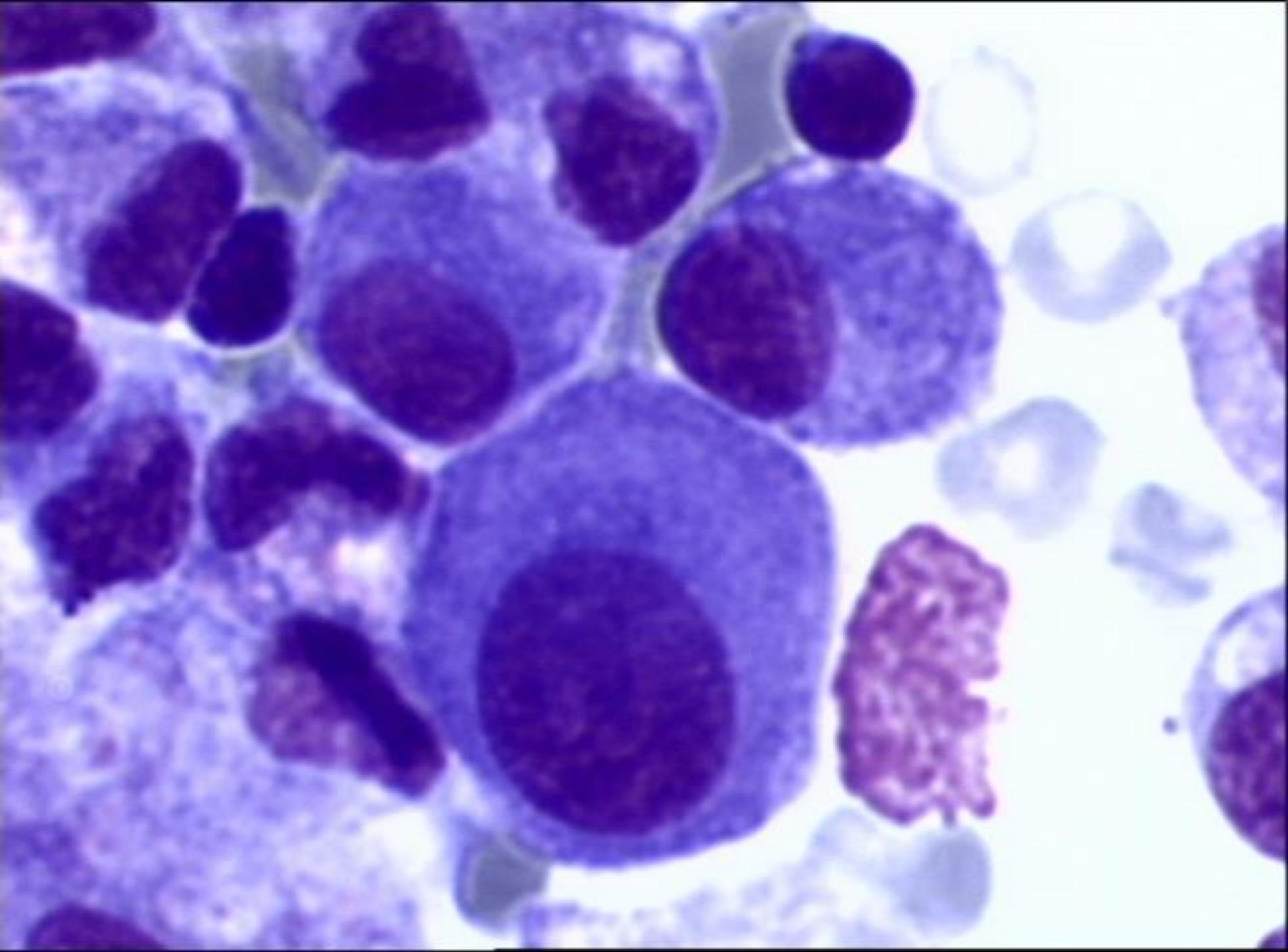

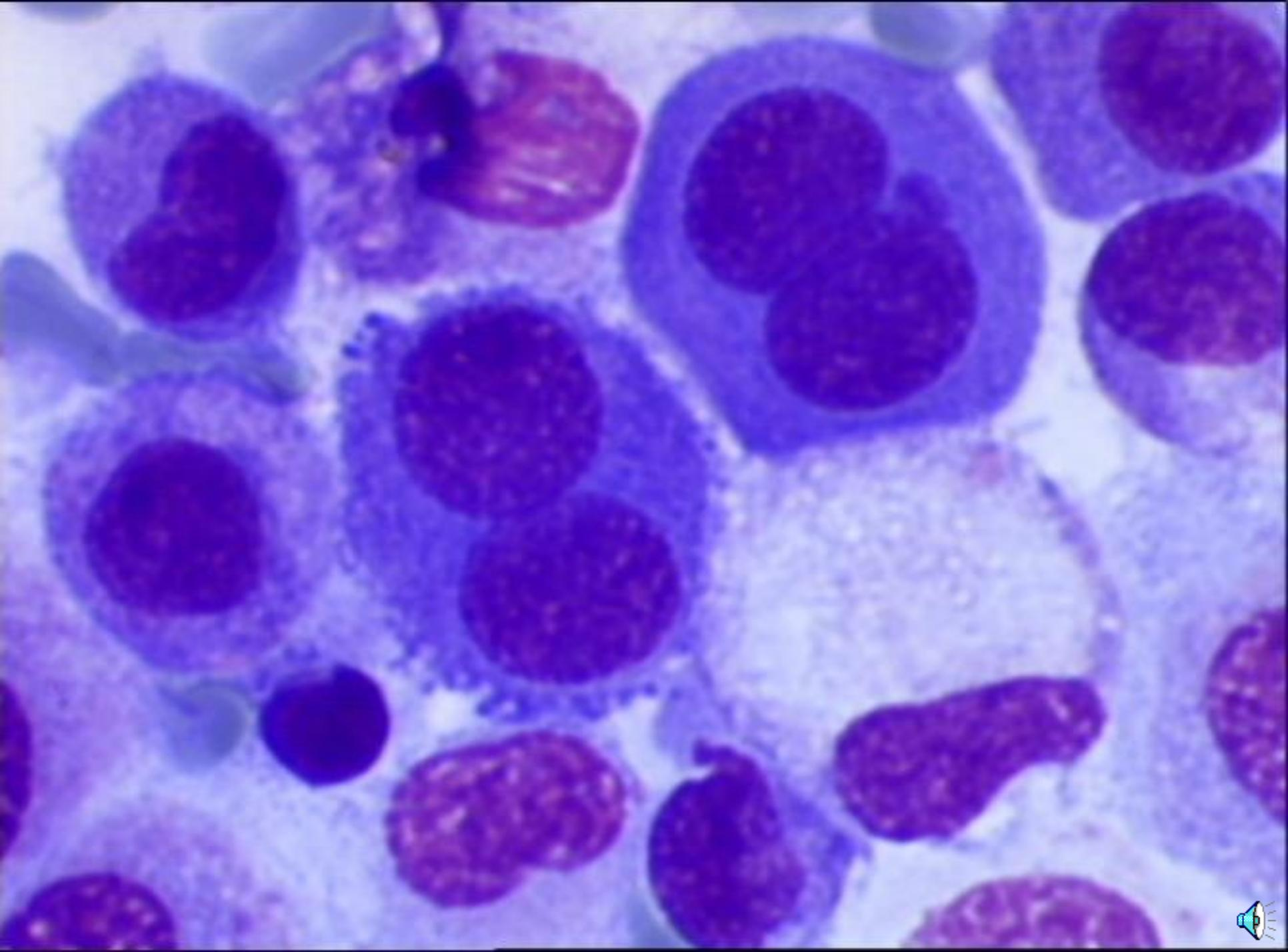

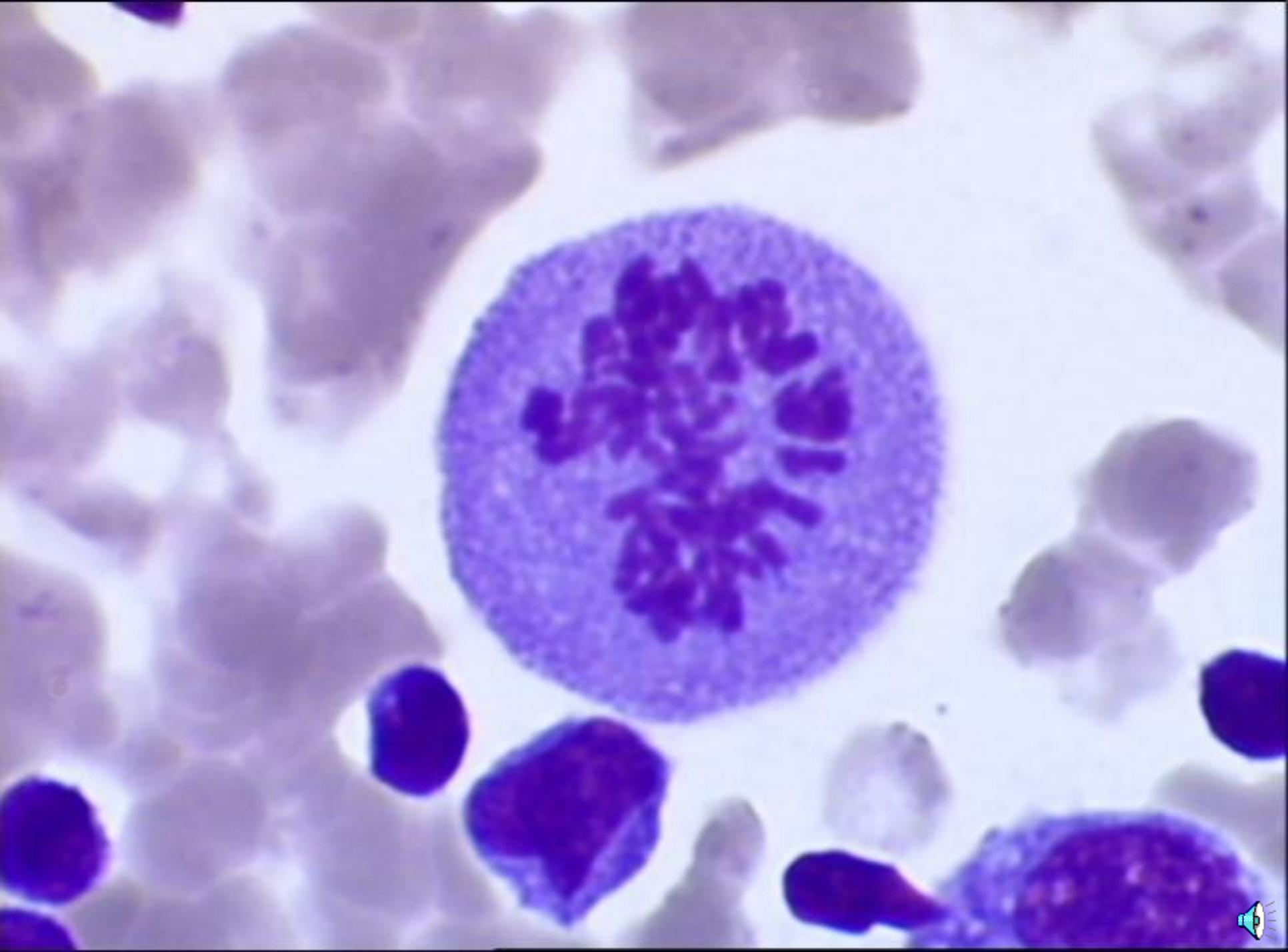

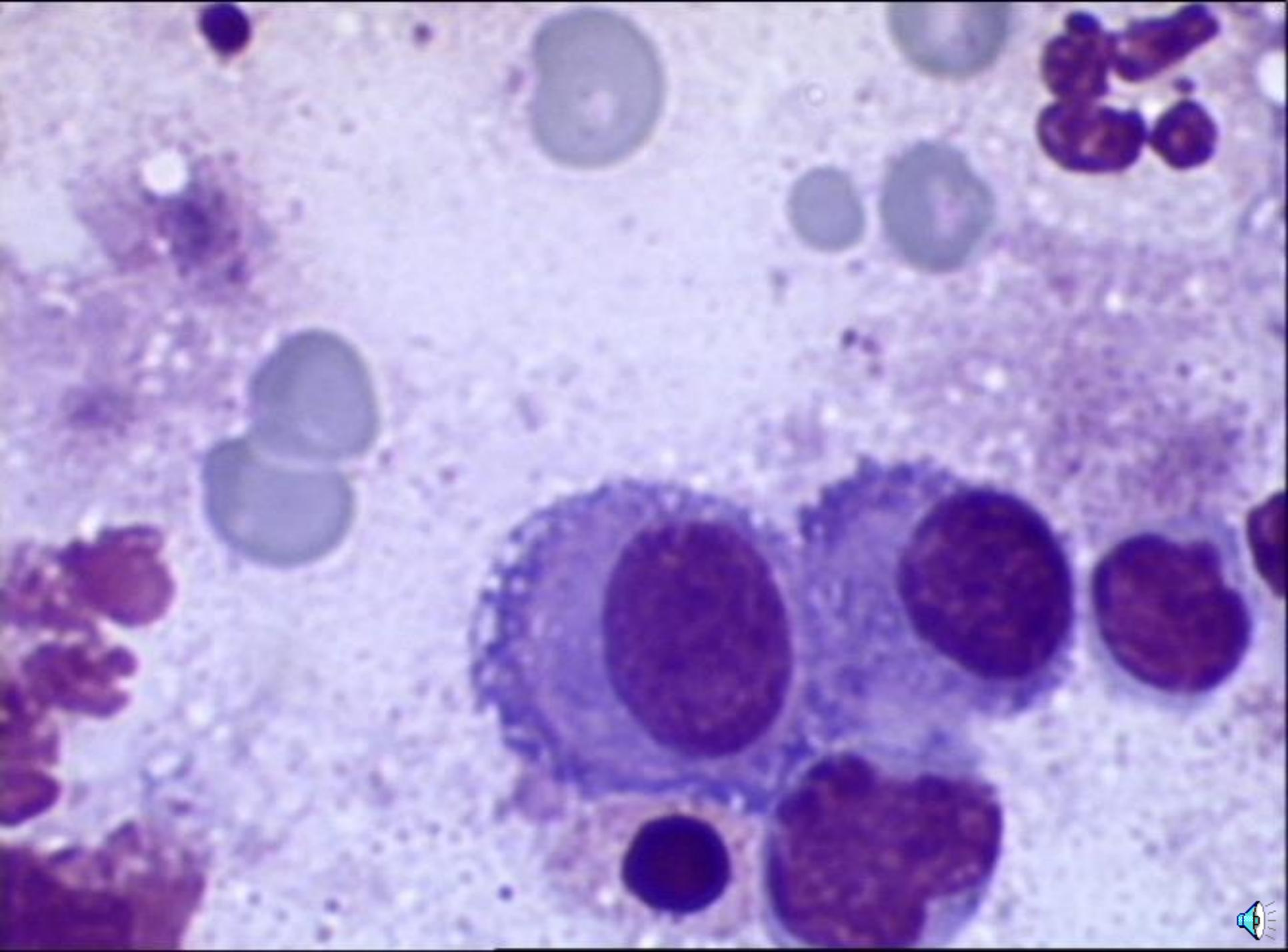

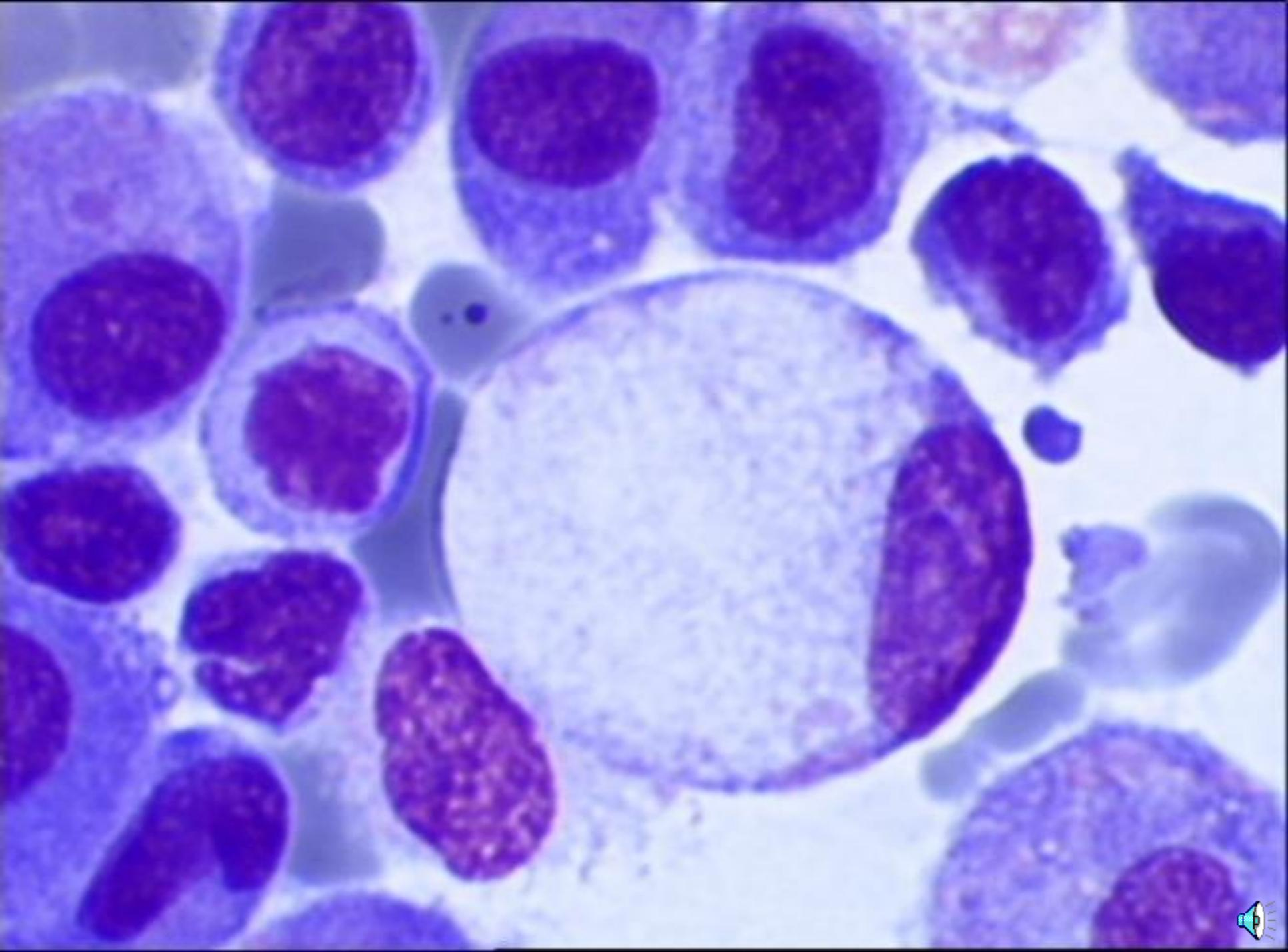

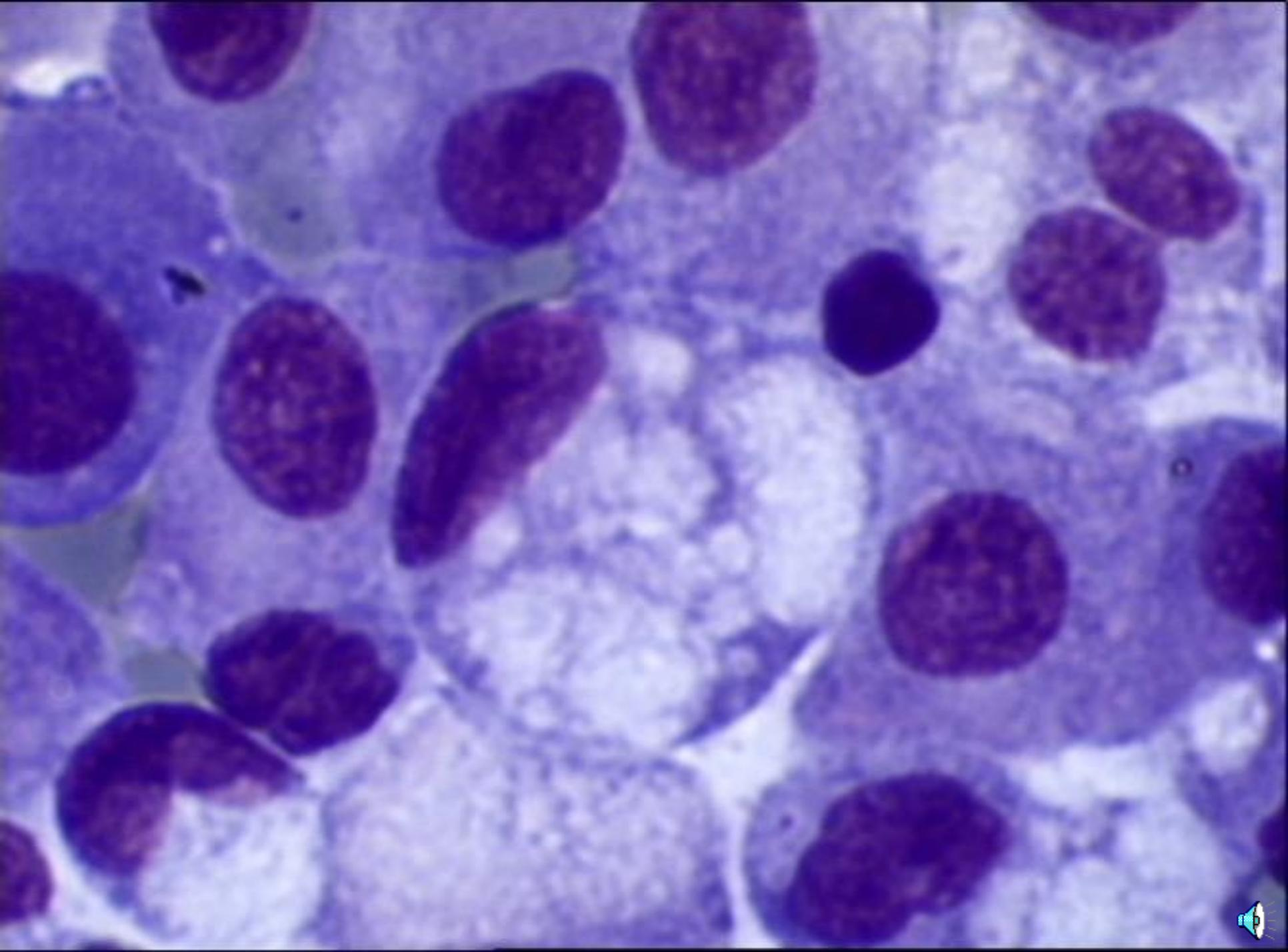

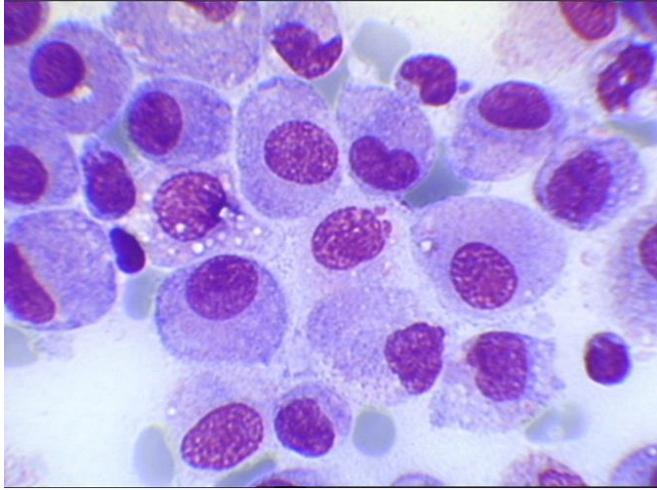

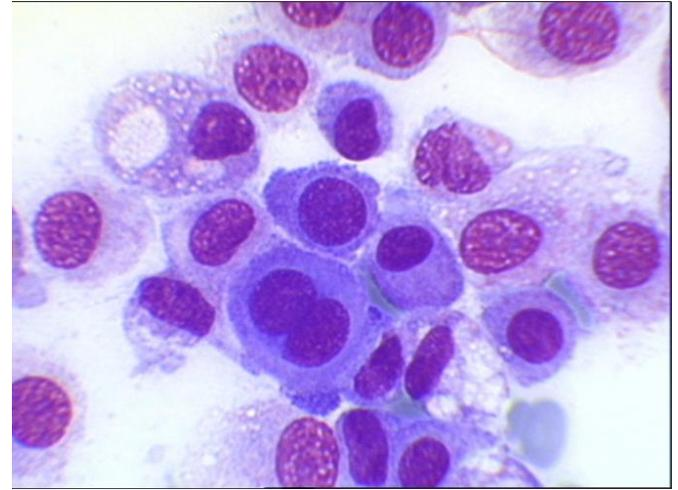

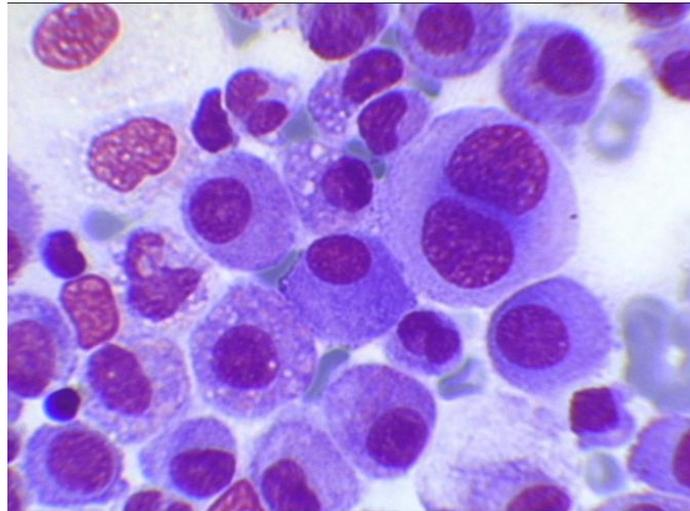

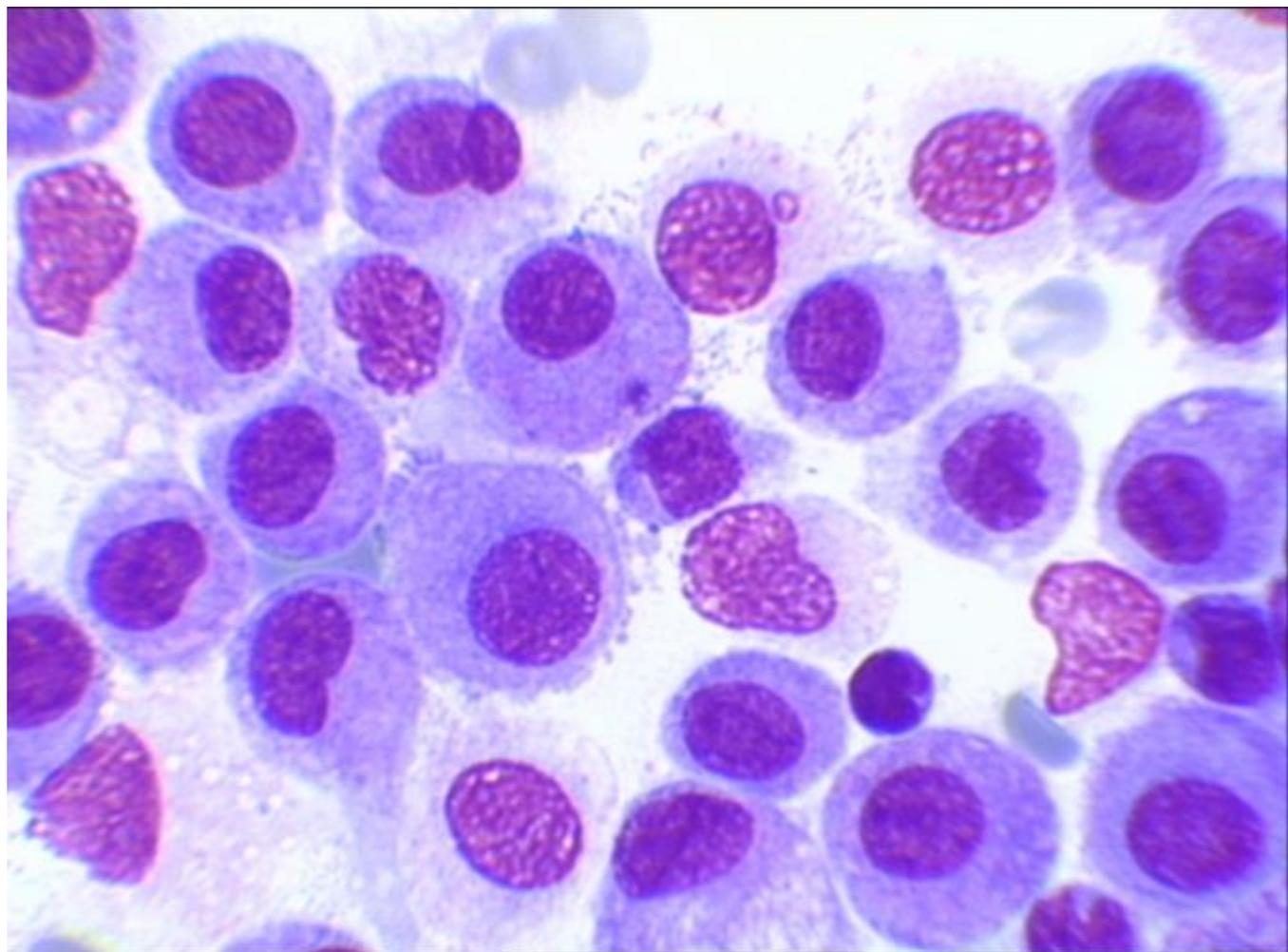

Versamento reattivo

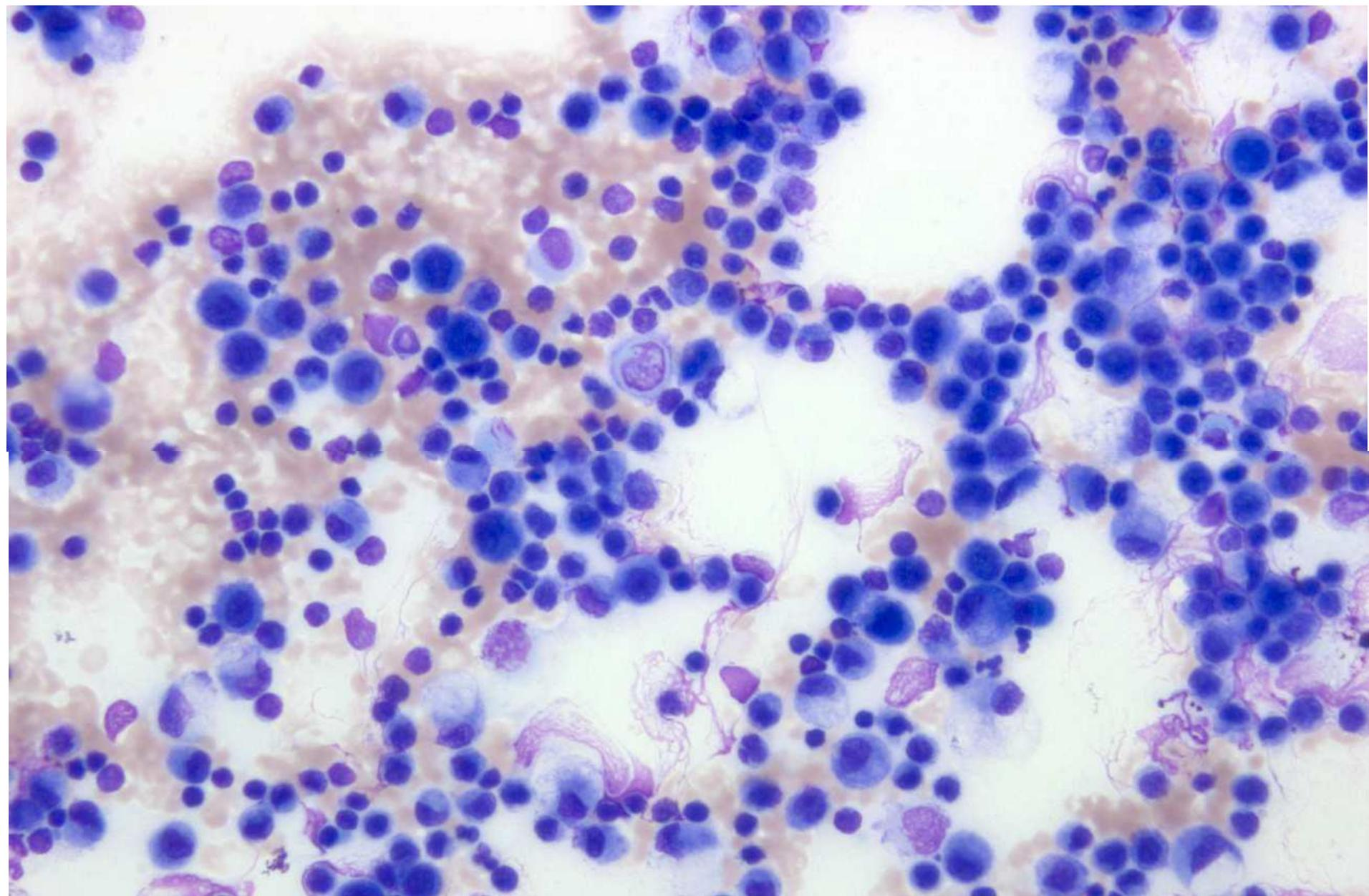

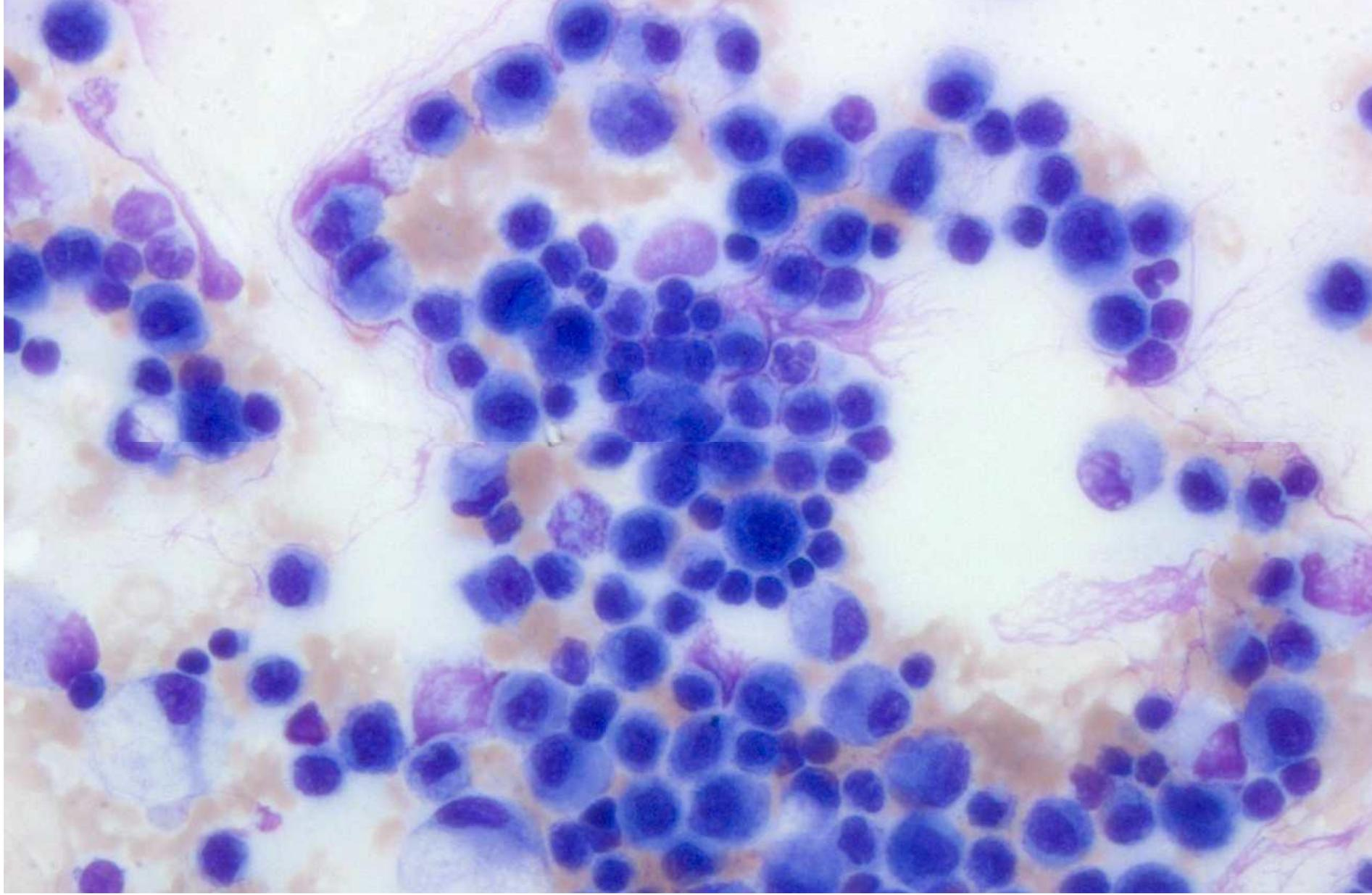

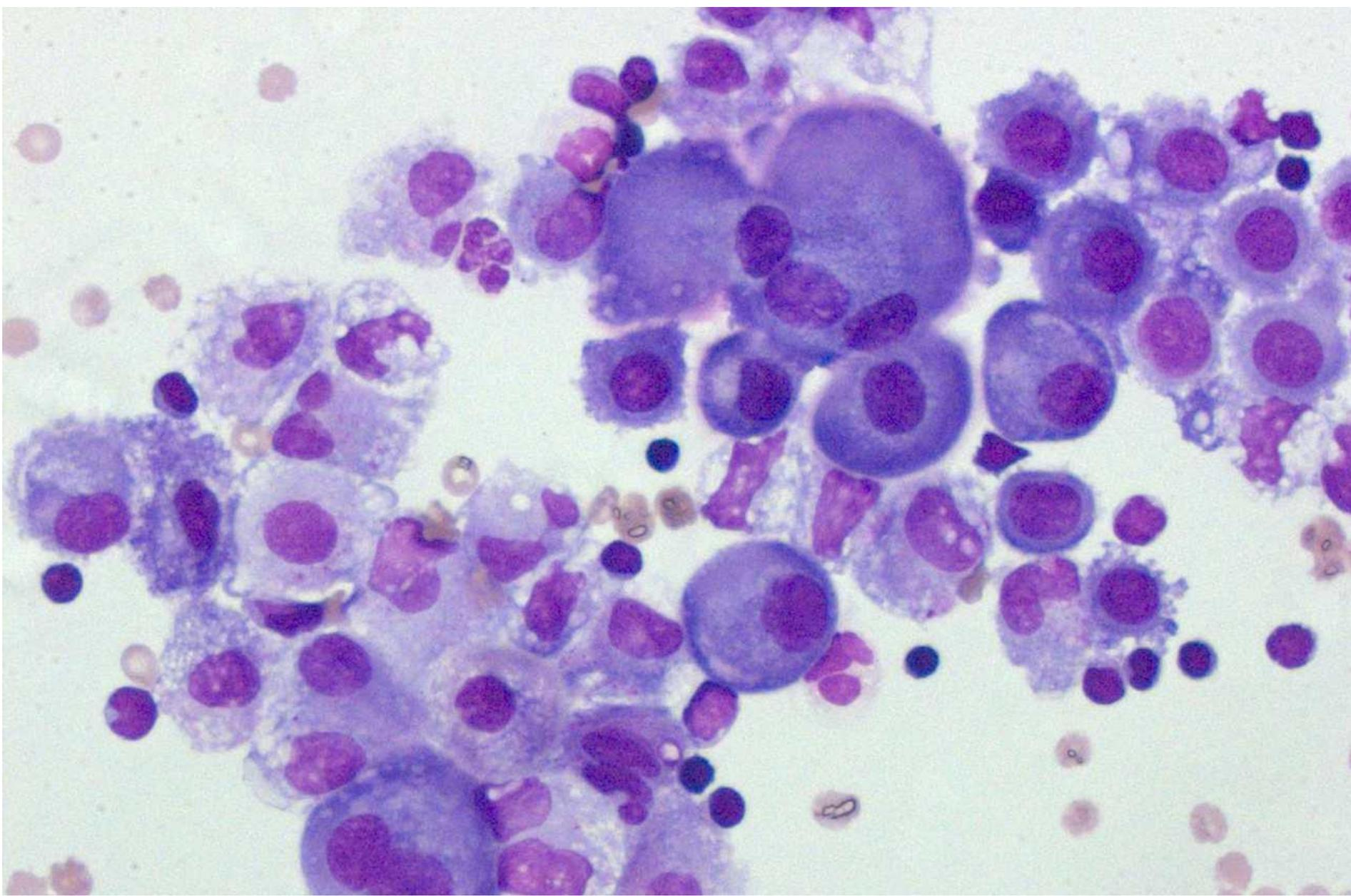

Versamento linfocitario





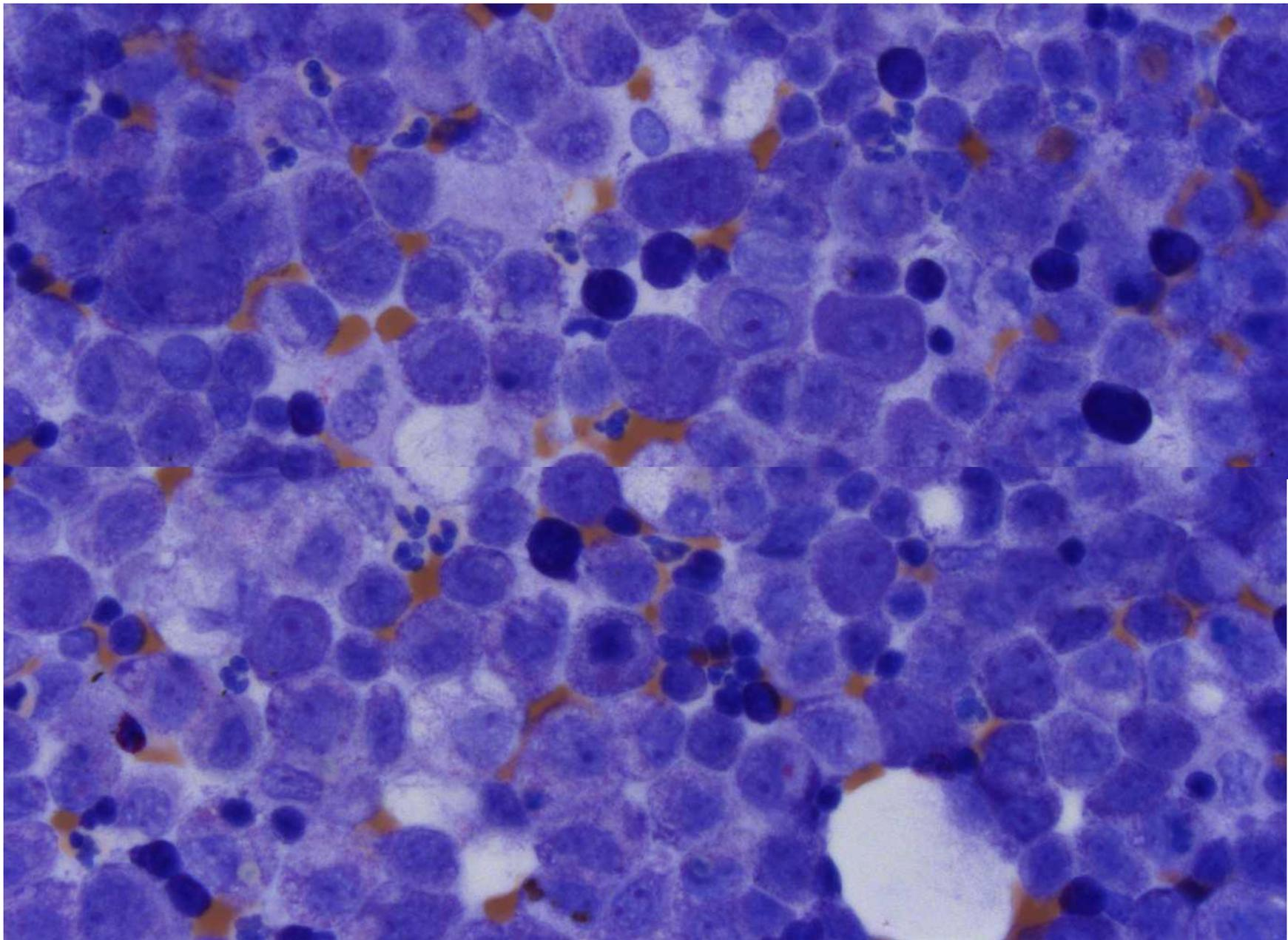

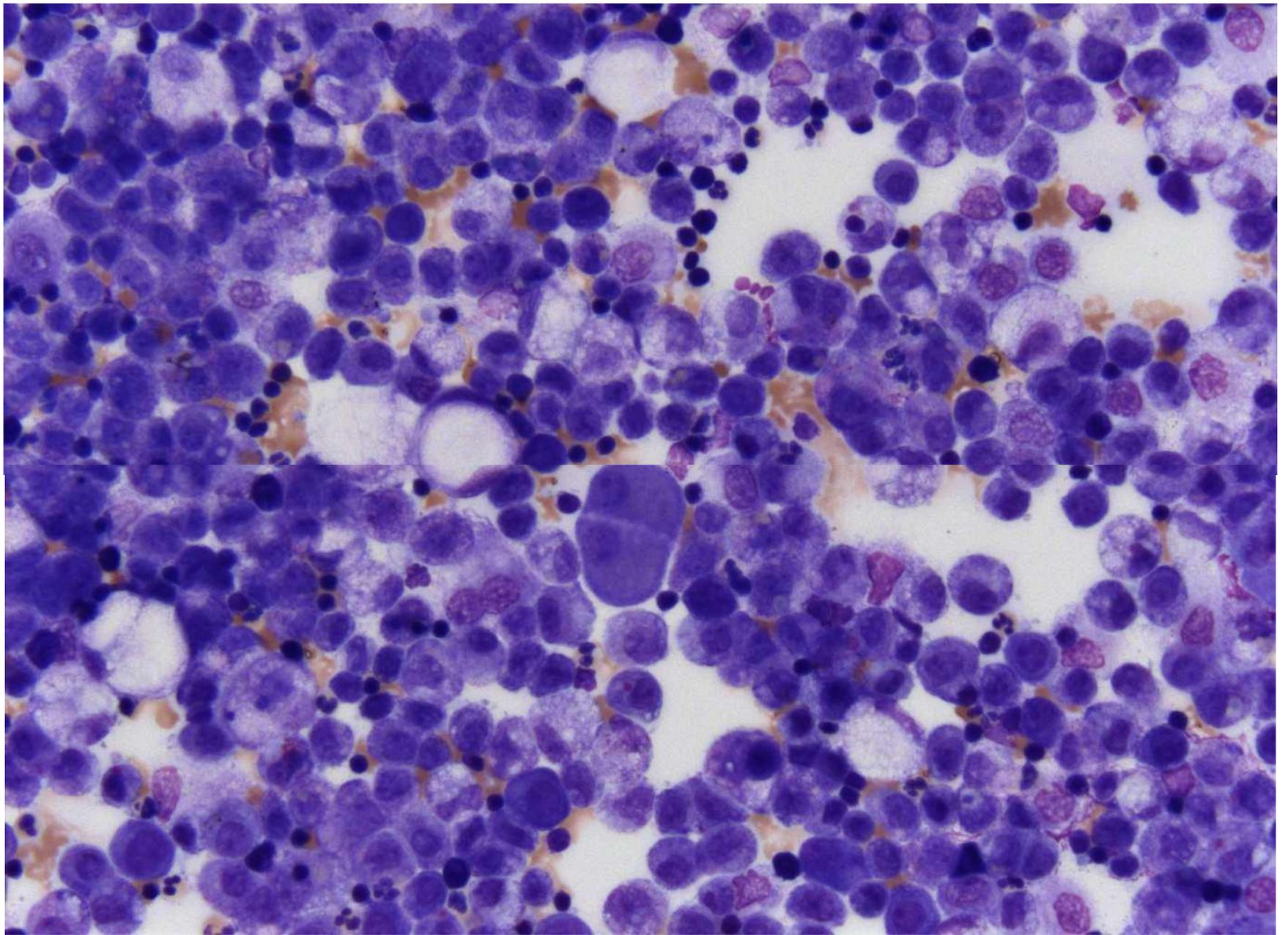

Lavaggio addome

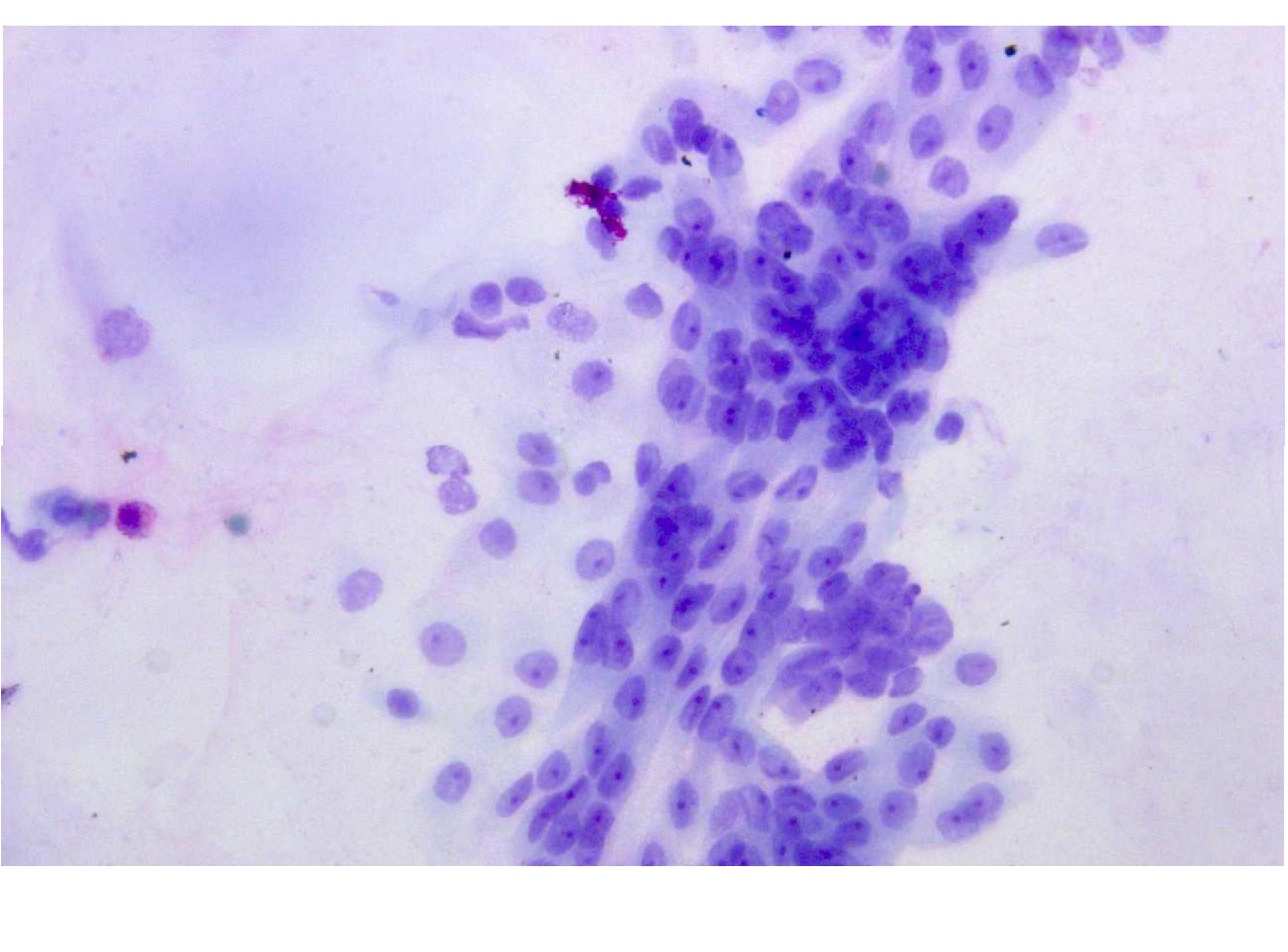

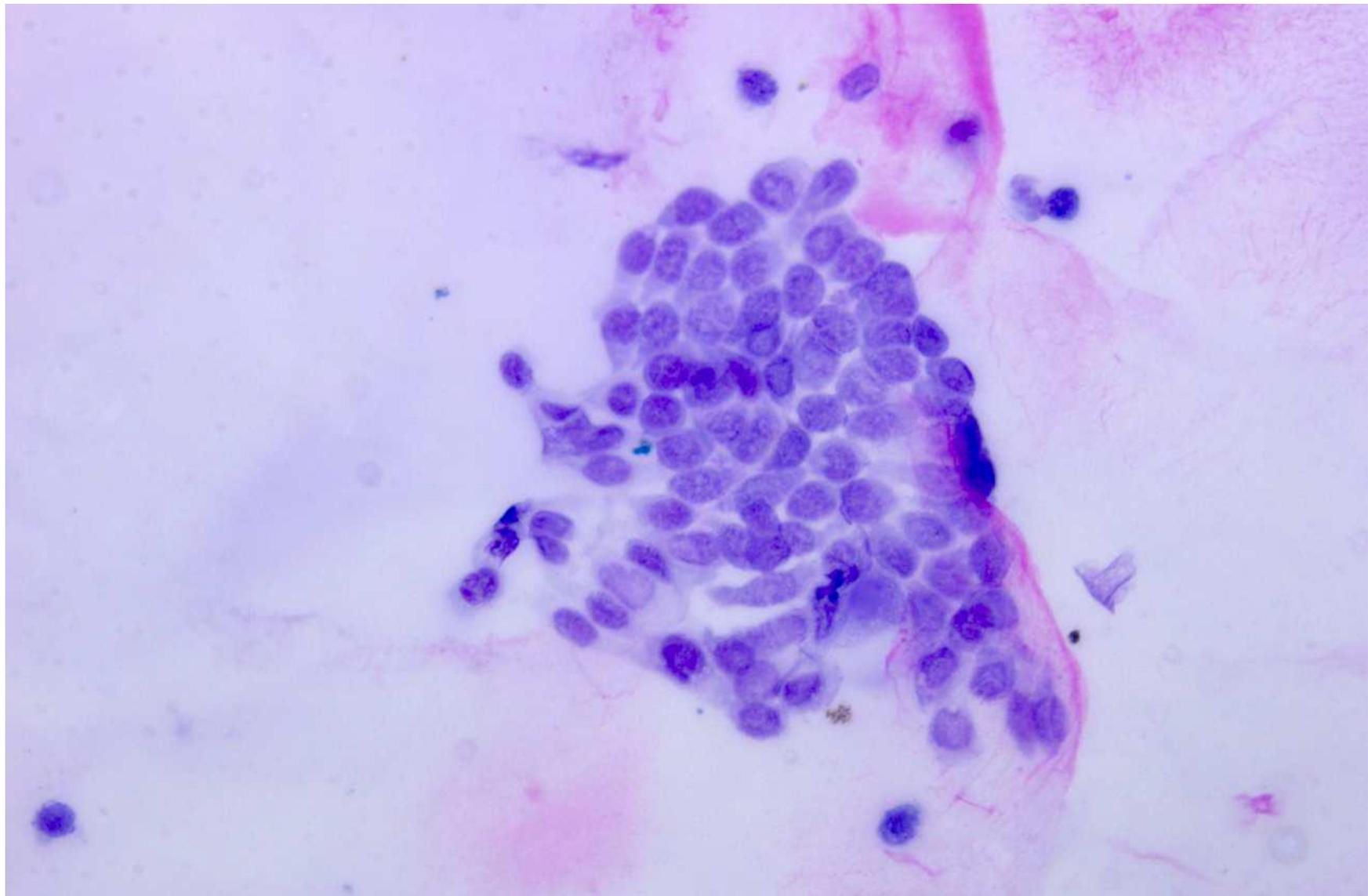

Versamenti maligni:Adenocarcinomi

Ascite, pz con massa ovarica e anamnesi e, 7 anni prima, ca lobulare mammella +CT, con recidiva cutanea dopo 4 anni



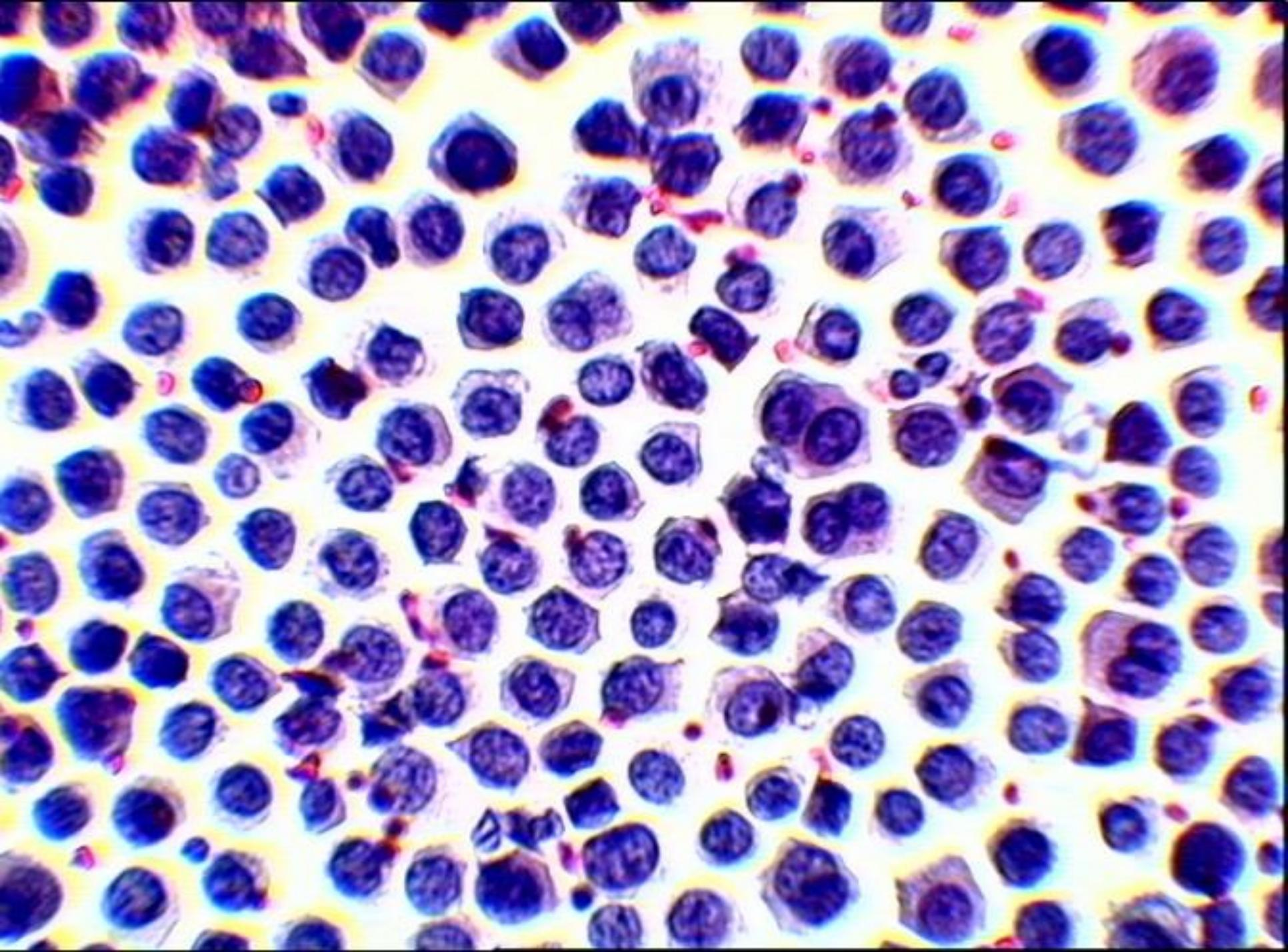

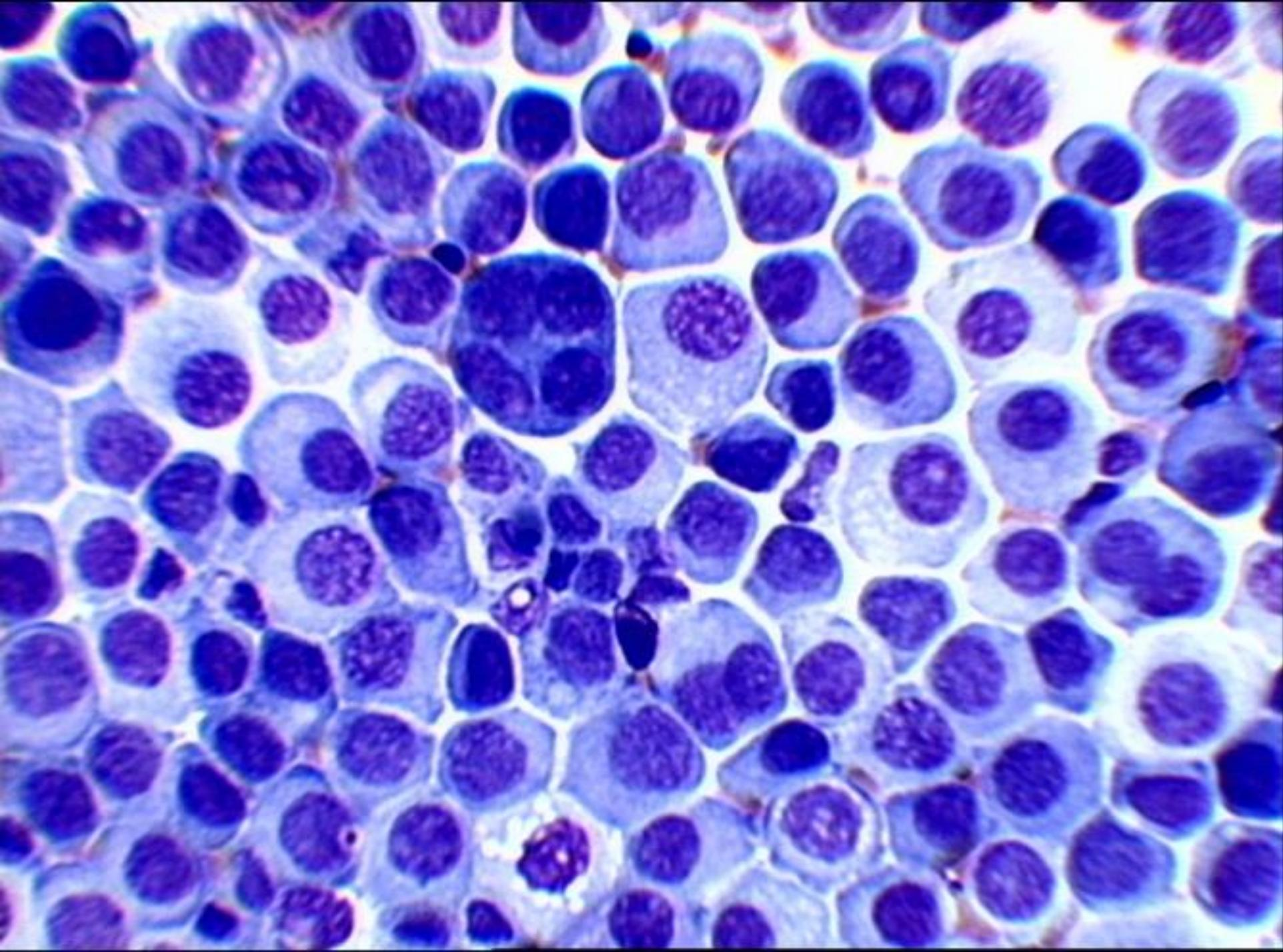

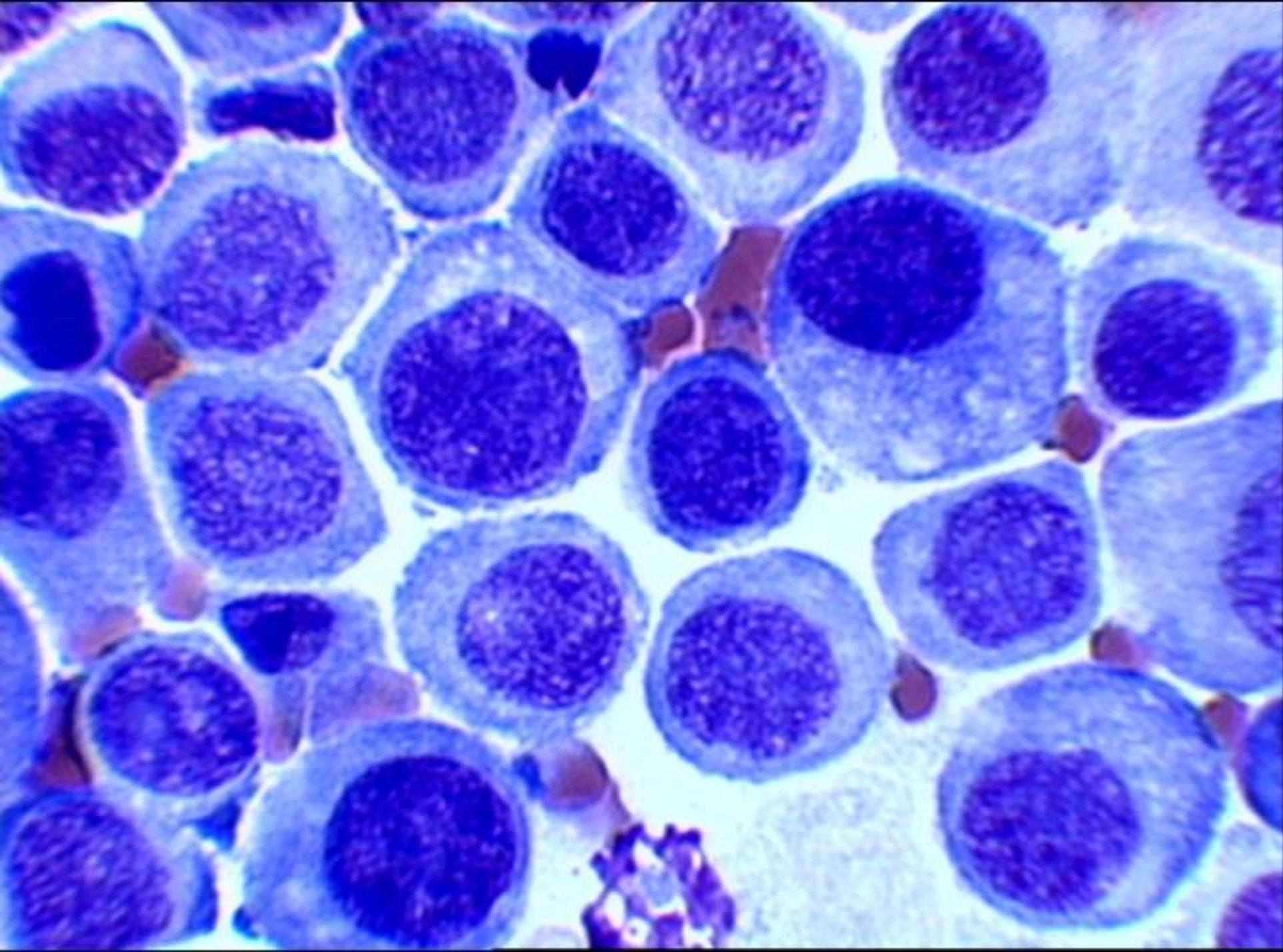

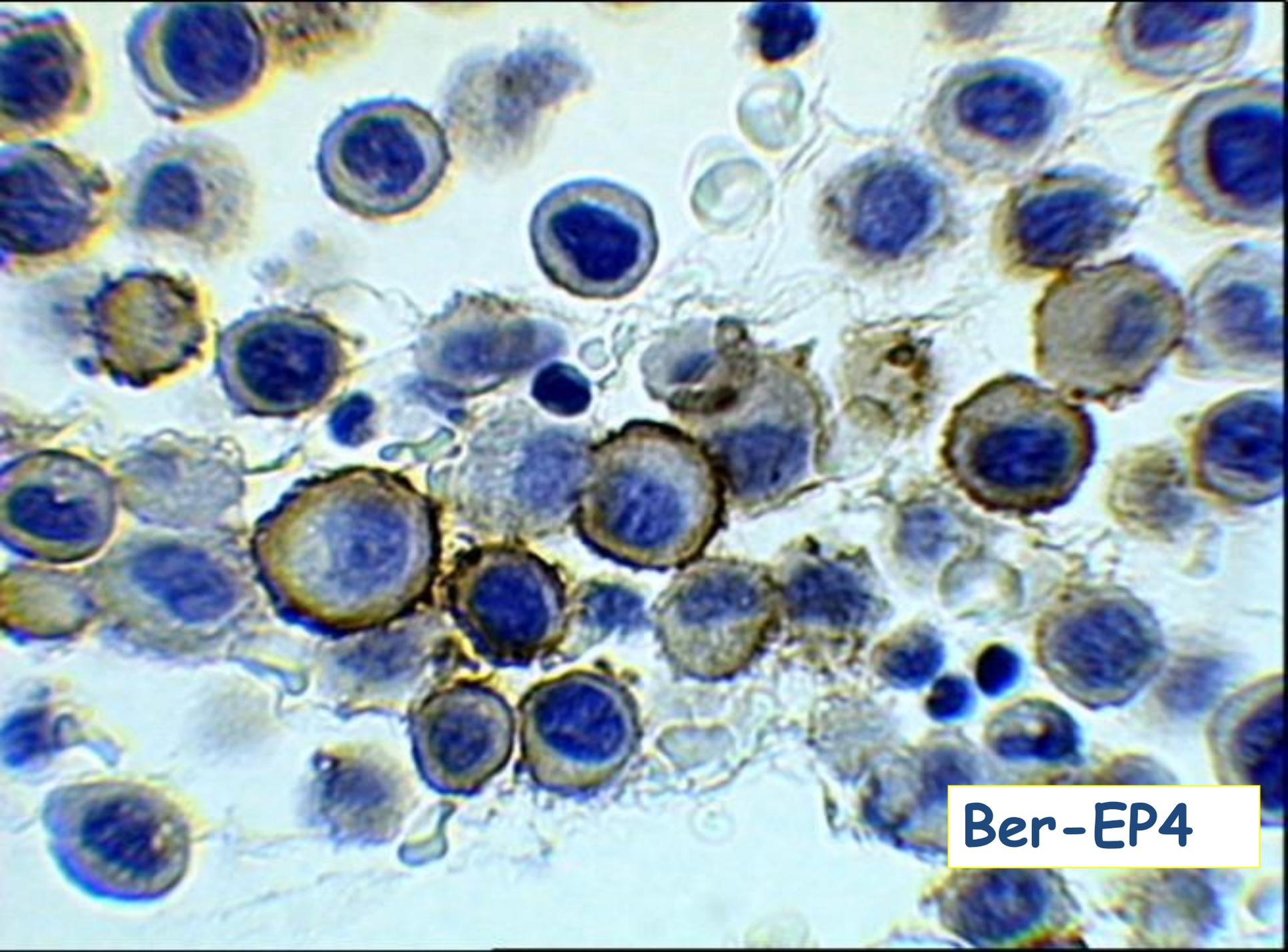

Ber-EP4

Carcinoma a piccole cellule



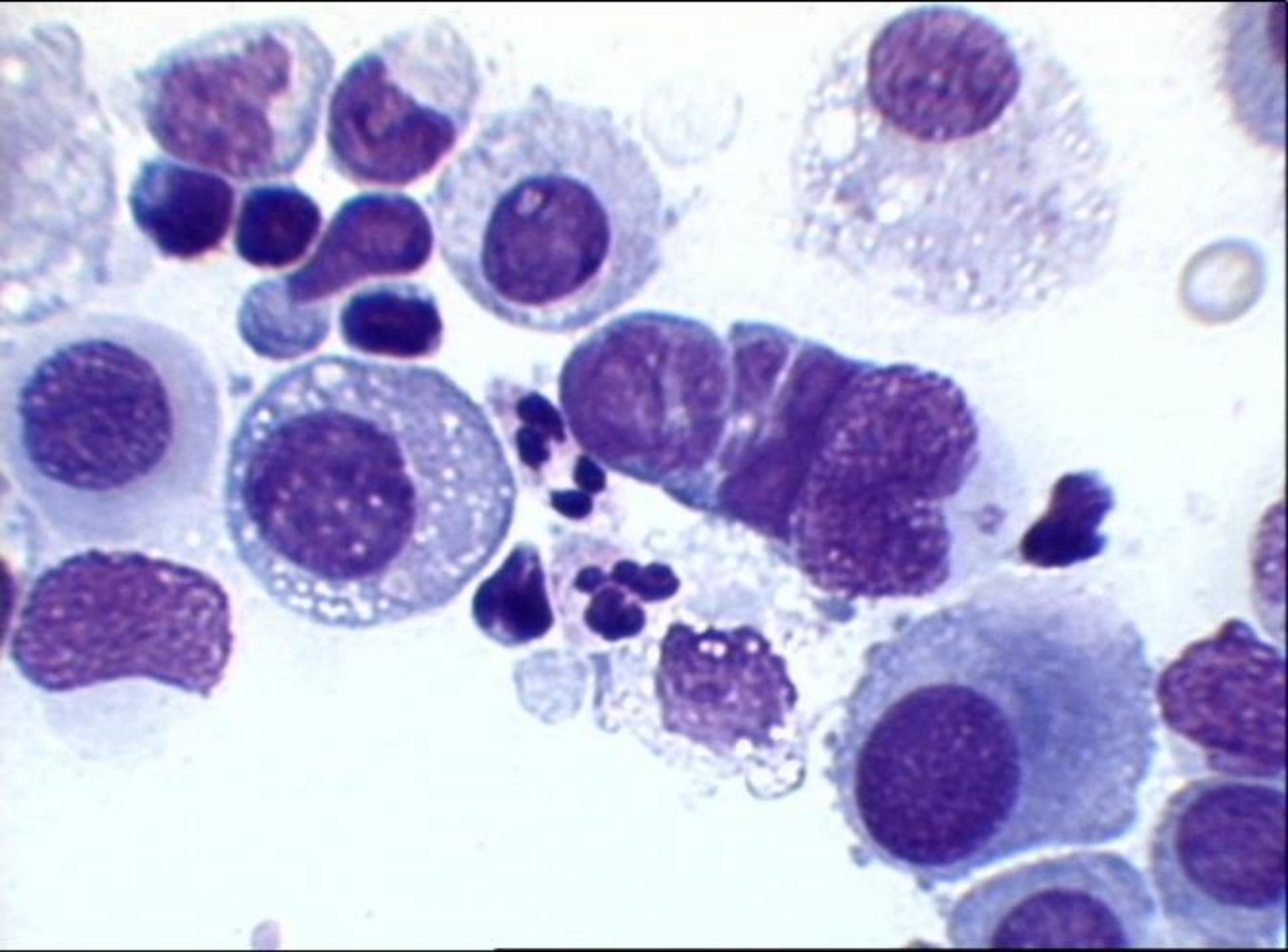

Melanoma





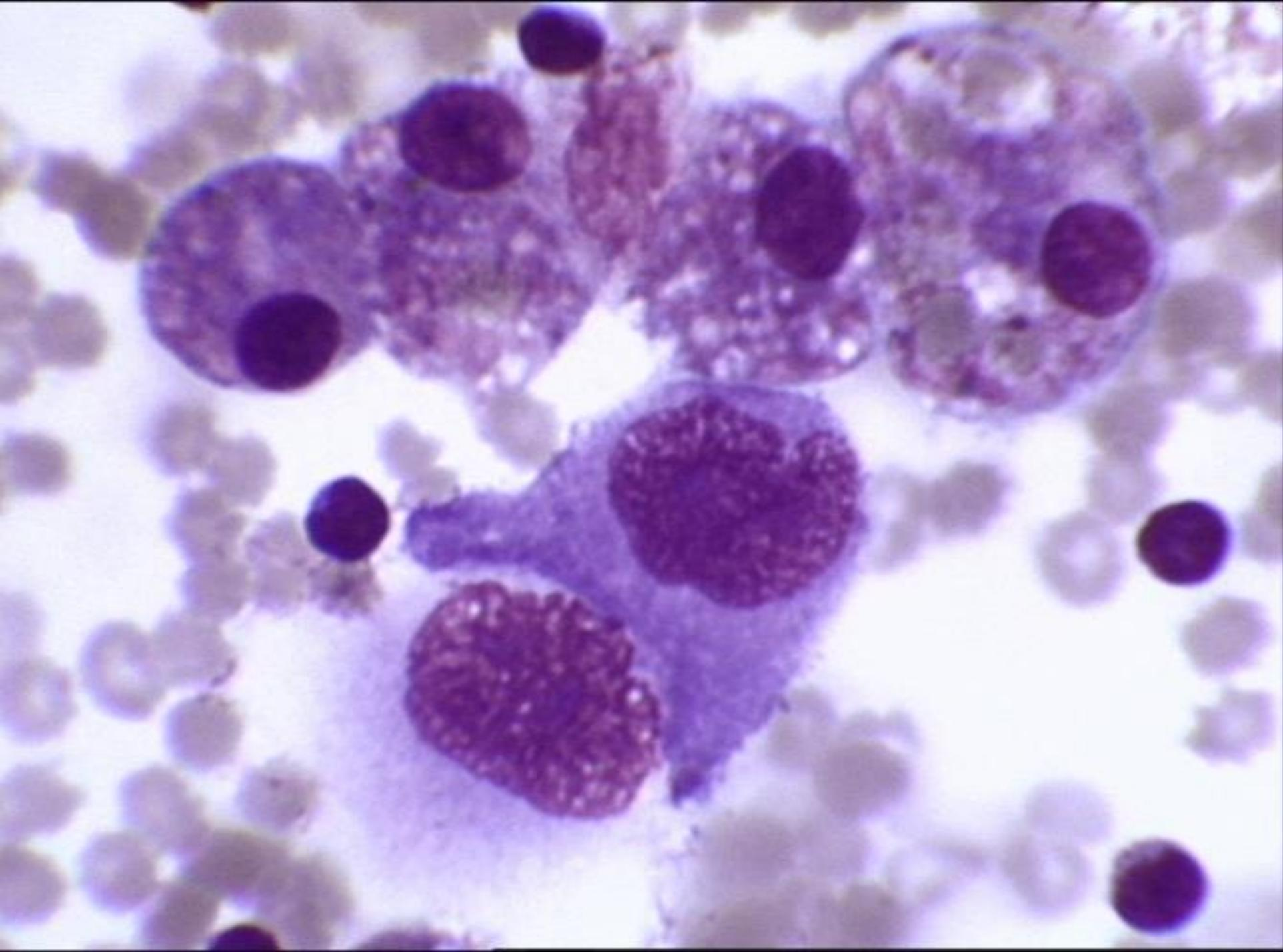

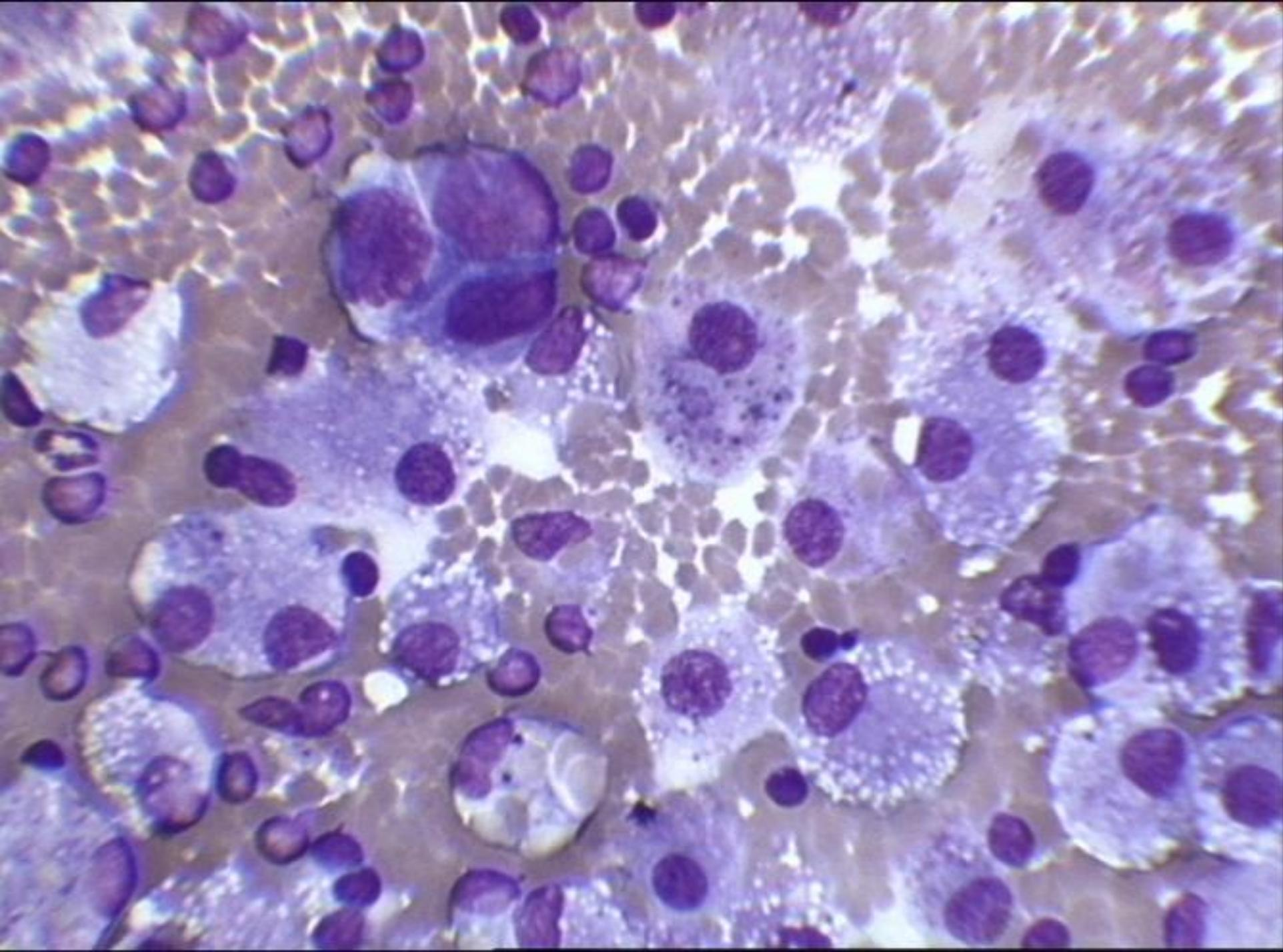

Mesotelioma maligno

